

Figure S1: Initial chest X-ray demonstrating pulmonary edema.

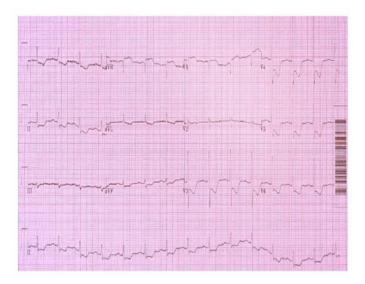

Figure S2: Initial electrocardiogram upon arrival at the emergency department demonstrating ST-elevation in lead aVR and diffuse ST depressions elsewhere.