

Obesity and fatty acid: An image article

Submitted: 01 June 2021; Accepted: 12 June 2021; Published online: 18 June 2021

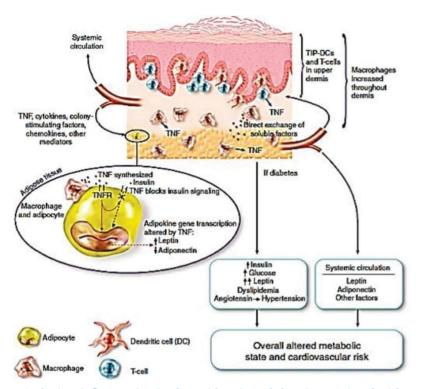

Figure 1: It depicts inflammation in the epidermis and dermis associated with psoriasis vulgaris, as well as inflammatory chemicals that may occur in the adipose tissue of obese people. According to the model, soluble factors from either dermal or adipose tissue beds might enter the systemic circulation, and there could also be direct interaction (diffusion) of substances between the two. The stages involved in inhibiting insulin signalling and altering the formation of adipokines by Tumour Necrosis Factor (TNF) are depicted.

Jeniffer Stewert*

Editorial Office, Clinical Investigation, London, UK

*Author for correspondence: stewertj@hotmail.com