

Localization of recurrent phosphaturic mesenchymal tumor in a child using ¹⁸F-FDG-PET/CT and ¹¹¹In-Octreoscan

A 13 year old boy with history of phosphaturic mesenchymal tumor of the proximal tibia, resected two years previously, developed biochemical evidence of recurrence. Radiographs and MRI of the resection site failed to identify the site of recurrence. ¹⁸F-FDG-PET/CT and ¹¹¹In-Octreoscan were performed concurrently, and both identified a site of abnormal uptake adjacent to the resection margin in the proximal tibia. Phosphaturic mesenchymal tumor is a rare pediatric tumor associated with tumor-induced osteomalacia. This unique case demonstrates the utility of nuclear medicine imaging in localizing recurrence of an uncommon tumor, and the potential role of ¹⁸F-FDG-PET/CT in managing these patients.

KEYWORDS: phosphaturic mesenchymal tumor, tumor induced osteomalacia, oncogenic osteomalacia, F-FDG-PET/CT, octreoscan

Introduction

Phosphaturic mesenchymal tumor is a rare tumor associated with tumor induced osteomalacia [1] (also referred to as oncogenic or oncogenous osteomalacia). To date, fewer than 400 cases have been described in the English literature [2], the majority in adults. This tumor can occur in bone or soft tissue, and has a predilection for the lower extremities, although it can occur anywhere along the axial and appendicular skeleton. It affects males and females approximately equally, and has been reported in patients 2-86 years of age. While this tumor is usually benign, local recurrence is common in the absence of wide surgical excision at the primary disease site. Rare malignant lesions have also been reported.

Phosphaturic mesenchymal tumor is a recognized cause of tumor-induced osteomalacia (TIO), which is characterized by osteomalacia with hypophosphatemia, hyperphosphaturia, and inappropriately low serum 1,25-hihydroxyvitamin D_3 [3]. TIO is induced by phosphaturic mesenchymal tumor cells through the secretion of fibroblast growth factor-23 (FGF-23), which has been identified as a causative agent of phosphate excretion [4], and can be useful as a tumor marker.

In patients presenting with TIO, or in patients with suspected recurrence of phosphaturic mesenchymal tumor, anatomic localization of the tumor can be challenging [5]. Multiple imaging modalities have been used for tumor localization, including anatomic imaging with radiographs, CT and MRI, as well as functional imaging with ¹⁸F-FDG-PET/CT, octreotide scintigraphy, and most recently ⁶⁸Ga-DOTATATE PET/CT [6-9].

Case Report

We report the case of a 13 year old boy initially diagnosed with phosphaturic mesenchymal tumor of the right proximal tibia at 11 years of age. He initially presented with knee pain. Radiographs and MRI demonstrated a mass within the right proximal tibia FIGURE 1. The radiographs also suggested findings of osteomalacia, with loss of bone mineral density and growth plate widening and irregularity. Initial laboratory values were notable for a low serum phosphorous of 2.6 (normal 3-5.7 mg/ dL), normal serum calcium of 9.9 (normal 8-10.5 mg/dL), normal parathyroid hormone of 21.9 (normal 10-65 pg/mL), low-normal 1,25-dihydroxyvitamin D of 18 (normal 15-75 pg/mL), and elevated FGF-23 of 332 (normal <230 RU/mL). These laboratory values were consistent with TIO.

A CT-guided biopsy was performed and the pathology revealed a typical osteoblastic lesion. The patient underwent a wide, en bloc tumor excision and reconstruction with an intercalary allograft and locking plate. The final pathology of the resected tumor revealed phosphaturic mesenchymal tumor, osteoblastoma like variant, with tumor approaching the medial resection margin. Four days following surgery the serum FGF-23 level returned to normal at <50 RU/ mL. The patient recovered well from surgery and was able to resume all of his physical activities.

Although his tumor was benign, given the close surgical margin he was followed serially with serum FGF-23 levels. Approximately 2

Mudge CS¹, Mack JW² & Voss SD^{*1}

¹Department of Radiology, Boston Children's Hospital, Boston, MA, USA

²Division of Pediatric Hematology/ Oncology, Dana Farber Cancer

*Author for correspondence

enhan.voss@childrens.harvard.ed

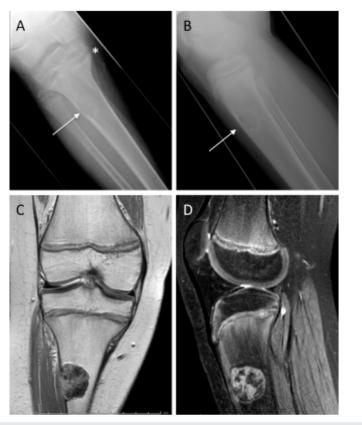

Figure 1. Radiographs and MRI of right tibial lesion. Radiographs (A, B) demonstrate a lucent lesion with thin sclerotic margin in the right proximal tibia (arrow), as well as widening and irregularity of the growth plate (*). Coronal proton density (C) and fat saturated T2-weighted (D) MR images confirmed the solid nature of the mass and excluded other lesionswithin the right tibia.

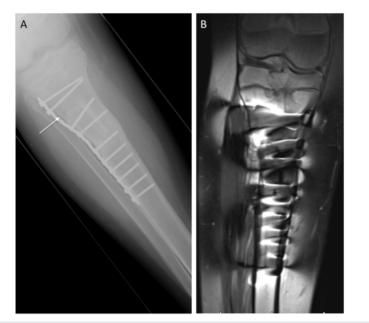

Figure 2. Post-surgical X-ray and MRI examinations. Radiographs (A) and coronal fat-suppressed T2-weighted MRI (B) demonstrate post-surgical changes. Cortical lucency (arrow) was thought to be post-surgical in etiology. MR images do not identify recurrent tumor, however susceptibility artifact from the hardware significantly limits the study and was not improved by use of metal-artifact reduction pulse sequences (not shown).

years following surgery, his FGF-23 level was again elevated at 390 RU/mL. Repeat testing one month later was also elevated at 360 RU/ mL. Recurrent tumor was suspected and radiographs and MRI of the right tibia were performed FIGURE 2. However, postsurgical changes and susceptibility artifact from the fixation hardware limited the evaluation and a site of tumor recurrence could not be identified. Subsequently ¹⁸F-FDG-PET/CT and ¹¹¹In-Octreoscan were performed, both of which identified an area of abnormal uptake along the proximal resection margin within the right tibia adjacent to the hardware FIGURE 3.

Based upon the imaging findings, the patient was taken to the operating room for resection of the proximal tibia lesion. At surgery, gross tumor recurrence was found, with cortical breakthrough. The final pathology confirmed phosphaturic mesenchymal tumor that was morphologically similar to that originally resected 2 years earlier. The patient recovered well from surgery. Repeat serum FGF-23 level performed five days after surgery was again normal at <50 RU/mL, and has remained such, now several months post resection.

Discussion

This case describes the successful use of both ¹⁸F-FDG-PET/CT and ¹¹¹In-Octreoscan in identifying the site of recurrence of a phosphaturic mesenchymal tumor. Despite elevated tumor markers and clinical suspicion for local recurrence, anatomic imaging with radiography and MRI was unable to locate the tumor.

Phosphaturic mesenchymal tumors are known to express somatostatin receptor 2A [10] and therefore can potentially be imaged with radiolabeled somatostatin analogues such as ¹¹¹In-pentetreotide and ⁶⁸Ga-DOTATATE, although ⁶⁸Ga-DOTATATE only recently (June, 2016) received FDA approval and is not yet routinely used in the USA. In a large series of 39 patients, Jiang et al were able to successfully localize the tumor in 95% of patients using ^{99m}Tc-octreotide scintigraphy [2], while Zhang et al., in their study of 44 patients, found ⁶⁸Ga-DOTATATE PET/CT had an overall accuracy of 97.7% [11]. However, somatostatin receptor scintigraphy does not identify all phosphaturic mesenchymal tumors and the availability of this radiopharmaceutical can be limited in some areas; furthermore ⁶⁸Ga DOTATATE has only recently been approved for use in the USA.

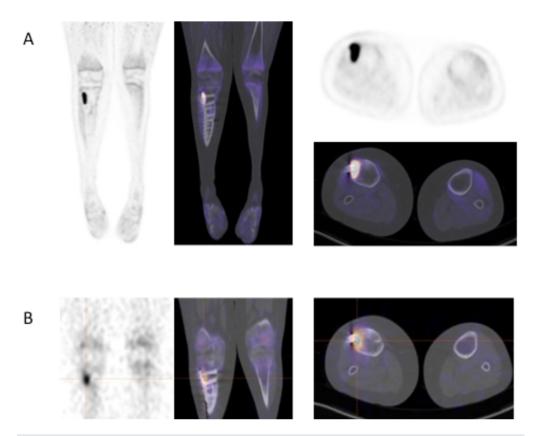

Figure 3. ¹⁸**F-FDG-PET/CT and** ¹¹¹**In-Octreosan Findings.** ¹⁸**F-**FDG-PET/CT (A) demonstrates focal intense uptake (SUVmax 16.4) corresponding to a subtle lucent lesion along the superior resection margin. SPECT images from ¹¹¹In-Octreoscan (B), fused to the CT images from the PET/CT demonstrate intense focal uptake that is concordant with the ¹⁸F-FDG-PET/CT findings.

Additionally, the ability to precisely localize subtle foci of ¹¹¹In-pentetreotide uptake can be challenging, particularly if SPECT/CT is not readily available for anatomic co-localization.

This case demonstrates the utility of functional imaging with either ¹⁸F-FDG-PET/CT or ¹¹¹In-Octreoscan for localizing a recurrent phosphaturic mesenchymal tumor, a rare and potentially overlooked cause of osteomalacia. There are few reports demonstrating the utility of ¹⁸F-FDG-PET/CT for localization of phosphaturic mesenchymal tumor. In one study, a case of FDG-avid disease was presented that was not identified by ¹¹¹In-Octreoscan [12]; a separate study of 6 patients with tumor induced osteomalacia found ¹⁸F-FDG-PET/CT to be positive in 4/6 patients with positive ⁶⁸Ga DOTATATE scans [13].

To our knowledge, this is the first reported case of phosphaturic mesenchymal tumor in a pediatric patient in whom concurrent ¹⁸F-FDG-PET/CT and ¹¹¹In-Octreoscan were used to identify and confirm a site of disease relapse.

¹⁸F-FDG-PET/CT has the advantage of being widely available, has superior sensitivity for detecting small metabolically active lesions, and can provide precise anatomic localization of any site of abnormal uptake, even as in this case with metal hardware present. While FDG does not specifically target phosphaturic mesenchymal tumors, as a radiopharmaceutical it has superior imaging characteristics as compared to ¹¹¹In-pentetreotide, including more prompt imaging (2-3 h post-injection vs. 24-48 h), higher resolution images, and superior radiation dosimetry. As such, whole body ¹⁸F-FDG-PET/CT may be the initial study of choice in evaluating patients in whom rising tumor markers suggest a site of metabolically active disease, reserving ¹¹¹In-Octreoscan (or where available ⁶⁸Ga-DOTATATE) for lesion confirmation, as needed, and for detecting occult sites of disease.

Disclosures

The authors report no disclosures.

REFERENCES

- Folpe AL, Fanburg-Smith JC, Billings SD et al. Most osteomalacia-associated mesenchymal tumors are a single histopathologic entity. Am. J. Surg. Pathol. 28, 1-30 (2004).
- Jiang Y, Xia WB, Xing XP *et al.* Tumor induced osteomalacia: An important cause of adultonset hypophosphatemic osteomalacia in China: Report of 39 cases and review of the literature. *J. Bone. Miner. Res.* 27, 1967-1975 (2012).
- Ghosh S, Sinha R, Bandyopadhyay R et al. Oncogenous osteomalacia. J. Cancer Res. Ther. 5, 210-212 (2009).
- Jan DeBeur SM, Finnegan RB, Vassiliadis J et al. Tumors associated with oncogenic osteomalacia express genes important in bone and mineral metabolism. J. Bone Miner. Res. 17, 1102-1110 (2002).
- 5. Ledford CK, Zelenski NA, Cardona DM *et al.* The phosphaturic mesenchymal tumor: Why is

definitive diagnosis and curative surgery often delayed? *Clin. Orthop. Relat. Res.* 471, 3618-3625 (2013).

- Clifton-Bligh RJ, Hofman MS, Duncan E et al. Improving diagnosis of tumor-induced osteomalacia with Gallium-68 DOTATATE PET/CT. J. Clin. Endocrinol. Metab. 98, 687-694 (2013).
- Roarke MC, Nguyen BD PET/CT localization of phosphaturic mesenchymal neoplasm causing tumor induced osteomalacia. *Clin. Nucl. Med.* 32, 300-301(2007).
- Von Falck C, Rodt T, Rosenthal H et al. Ga68-DOTANOC PET/CT for the detection of mesenchymal tumor causing oncogenic osteomalacia. Eur. J. Ncul. Med. Mol. Imaging 35, 1034 (2008).
- Jan de Beur SM, Streeten EA, Civelek AC et al. Localisation of mesenchymal tumours by somatostatin receptor imaging. *Lancet* 359, 761-763 (2002).

- Houang M, Clarkson A, Sioson L et al. Phosphaturic mesenchymal tumors show positive staining for somatostatin receptor 2A (SSTR2A). Human. Pathology 44, 2711-2718 (2013).
- Zhang J, Zhu Z, Zhong D *et al.* Ga68 DOTATATE PET/CT is an accurate imaging modality in the detection of culprit tumors causing osteomalacia. *Clin. Nucl. Med.* 40, 642-646 (2015).
- Dupon JL, Mahammedi H, Prie D *et al.* Oncogenic osteomalacia: Diagnostic importance of fibroblast growth factor 23 and F-18 fluorodeoxyglucose PET/CT SCAN for the diagnosis and follow-up in one case. *Bone* 36, 375-378 (2005).
- Agrawal K, Bhadada S, Mittal BR *et al.* Comparison of 18F-FDG and 68Ga-DOTATATE PET/CT in localization of tumor causing oncogenic osteomalacia. *Clin. Nucl. Med.* 40, e6-e10 (2015).