

Imaging characteristics of mature cystic teratoma

KEYWORDS: computed tomography, mature cystic teratoma

Mature cystic teratoma is one of the most common, slow growing ovarian neoplasm found in a wide range of patient population. They are usually composed of elements two out of three germ cell layers like ectoderm, endoderm or mesoderm. It can be detected by ultrasound or CT scan with characteristic imaging findings. Presence of abundant fat, calcification or dentals components are often seen. Large lesions tend to have malignant potential (FIGURES 1 and 2).

Sindhu Kumar³

Department of Radiology, University of Virginia Medical Center, Virginia 22901, USA

*Author for correspondence

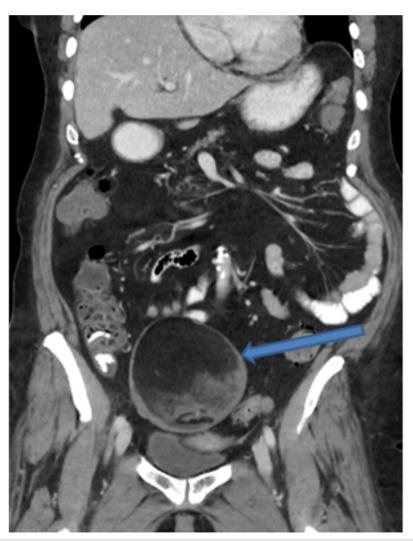

Figure 1. CT Abdomen and pelvis demonstrates a well defined large mass with internal fatty components (hypodense area denoted by arrow) arising from the right ovary consistent with mature cystic teratoma given large fatty components.

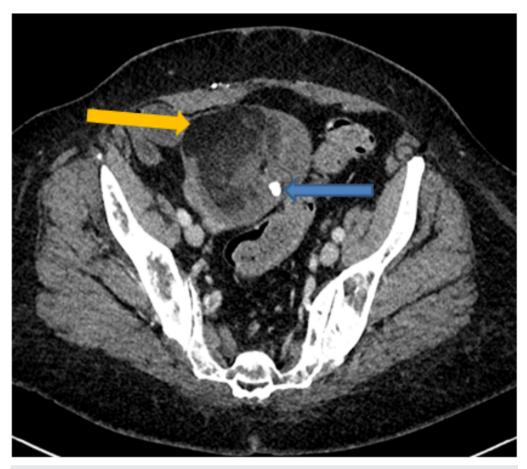

 $Figure \ 2.\ CT\ scan\ shows\ large\ mass\ with\ fatty\ components\ (arrow)\ and\ calcification\ (arrow)\ consistent\ with\ mature\ cystic\ teratoma.$